



## Ictal Urinary Urge in a Focal Temporal Lobe Epilepsy

## **Case Report**

Mariam Alkhawaja.MD1, Issam Alkhawaja.MD,MSc 2

1. Neurologist. Prince Hamza Hospital. Amman, Jordan. 2. Pediatric Neurologist. Albashir Hospital. Amman, Jordan.

## **CASE PRESENTATION:**

An 8 years old male patient with mild Intellectual Disability, low school performance, Hyperactive behavior, was referred from a rural area, due to daily episodes, since 4 years, of 1-2 minutes duration, characterized by agitation, desperate behavior simulating urinary urgency, left hand catching external genitalia, decreased visual contact and communication with his surrounded, genital discomfort sensation and defecation (in few episodes), with no urination and. All episodes were preceded by unpleasant feeling in his stomach. For 2 years, these episodes were interpreted as a behavioral disorder.

**Brain MRI:** Initial Brain MRI at 6 years old was interpreted as normal. The Brain MRI was repeated 3 years later (August 2018), showing evident right temporal mesial sclerosis.

**EEG:** First EEG was a normal record, without any abnormalities or epileptic activity, second prolonged EEG showed Right Temporal-Frontal and Left Central Epileptic Activity, and started on Carbamazepine achieving good response of episodes.

Modificado hoy a las 10:38 a. m.
# Manual
35 Wind-wind with the formation of the state
# many water with process of process of the second of the
# when he was the second of the contraction of the second
2 minimum marine de la processa de la processa de la compansa del la compansa de
2. while the while while we have a second of the second of
3
3 when the same of
Marine and the second of the s
a him was a same and the same a
#
2 white will and heart of a willight of the will be a state of a control of a state of a
10 mm 1 m
195° 27 27 29 1 29 1 29 29 29 29 20 20 20 20 20 20 20 20 20 20 20 20 20
مانی-۱ pdf Modificade hoy a las 1038 a.m.
# www.hamanahamaham
man had been been a second to the second that the second to the second t
= ~~~~~~~~~~~~~~~~~~~~~~~~~~~~~~~~~~~~
#
15 may many Many Many Many Many Many Many Many M
3° man hay hay man hay man hay man hay be a fine of the formand the first of the formand the first of the formand the first of the firs
B My Market Commencer Comm
3 maring maring and a second and the
: which will be a second the seco
The way with the same with the
: ~~~~~~~~~~~~~~~~~~~~~~~~~~~~~~~~~~~~
: which was a superior of the
" and while the work of the second will be the second with the second with the second will be the second will be the second will be the second with the second will be the se
: manufacture of the second of
5 - many market many many many many many many many many
27" se "" (set ) " (s

## **DISCUSSION**

Temporal lobe epilepsy is the most frequent epilepsy in the adult population, presenting less frequent during childhood. The main etiologies of temporal lobe epilepsy childhood are developmental tumors and focal cortical dysplasia, besides temporal medial sclerosis.2 more than 75% evolve to a refractory epilepsy with major impacts on the physiological, neurobiological and social development.3

Identifying the temporal lobe epilepsy can be a challenge in some cases due to its extensive semiological variety of presentation, and sometimes can be confused with epilepsies that originate from other lobes, even with psychogenic events. That's why the knowledge and recognition of ictal and interictal phenomena allows an earlier diagnosis and adequate therapeutic approach.

*Ictal urinary urge* is a rare symptom of focal epilepsy usually localizing to the non-dominant hemisphere, due to the complexity and multiple localizations that controls micturition, and can presents as an aura or as an interictal symptom. The prevalence of ictal urinary urge ranges from (0.4 - 3%). 4

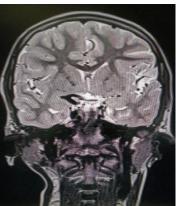

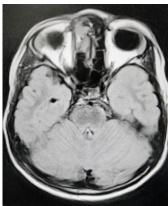

**CONCLUSION** 

Ictal Urinary urge is a rare autonomic symptom that has a high lateralization value to the non dominant hemisphere, specifically the temporal lobe, and must be considered and differentiated than ictal urination.

REFRENCES: 1. Gastaut H. Dictionary of epilepsy: part 1. Definitions. Geneva: World Health Organization, 1973.

- 2. Renata C. Franzon; Marilisa M. Guerreiro. Temporal lobe epilepsy in childhood: review article. J. epilepsy clin. neurophysiol. vol.12 no.1 suppl.1 Porto Alegre Mar. 2006.
- 3. Kellinghaus et al. Lateralizing value of epileptic nystagmus. Epilepsy & Behavior 13(4):700-2. September 2008.
- Yilmaz S, Gokben S, Turhan T, Serdaroglu G, Tekgul H. Ictal urinary urge: localization and lateralization value in a pediatric case. Childs Nerv Syst. 2015 Dec;31(12):2383-5.